Analysis of Cerebral Shape in Williams Syndrome

J. Eric Schmitt, AB; Stephan Eliez, MD; Ursula Bellugi, EdD; Allan L. Reiss, MD

Background: As a neurobehavioral disorder with a specific neurocognitive profile and a well-defined genetic etiology, Williams syndrome (WMS) provides an exceptional opportunity to examine associations among measures of behavior, neuroanatomy, and genetics. This study was designed to determine how cerebral shape differs between the brains of subjects with WMS and those of normal controls.

Subjects: Twenty adults with clinically and genetically diagnosed WMS (mean \pm SD age, 28.5 \pm 8.3 years) and 20 healthy, age- and sex-matched controls (mean \pm SD age, 28.5 \pm 8.2 years).

Design: High-resolution structural magnetic resonance imaging data were used for shape-based morphological analysis of the right and left cerebral hemispheres and the corpus callosum. Statistical analyses were performed to examine group differences.

Results: Both right and left cerebral hemispheres of subjects with WMS bend to a lesser degree in the sagittal plane than normal controls (P<.001). The corpus callosum also bends less in subjects with WMS (P=.05). In addition, subjects with WMS have decreased cerebral (P<.001) and corpus callosum (P<.001) midline lengths.

Conclusions: Subjects with WMS have significantly different cerebral shape from normal controls, perhaps due to decreased parieto-occipital lobe volumes relative to frontal regions. The similar observation in the corpus callosum may be associated with a decreased size of the splenium in WMS. These findings may provide important clues to the effect of genes in the WMS-deleted region on brain development.

Arch Neurol. 2001;58:283-287

From the Stanford Psychiatry Neuroimaging Laboratory, Department of Psychiatry and Behavioral Sciences, Stanford University School of Medicine, Stanford, Calif (Mr Schmitt and Drs Eliez and Reiss); and the Laboratory for Cognitive Neuroscience, the Salk Institute for Biological Studies, La Jolla, Calif (Dr Bellugi).



ILLIAMS syndrome (WMS) is a rare genetic disorder caused by a hemizygous deletion on the

long arm of chromosome 7.1-5 It is characterized by a variety of physical manifestations, including infantile hypercalcemia, supravalvular aortic stenosis, other cardiac and vascular problems, as well as delayed motor and cognitive development.6-8 Adolescent and adult individuals with WMS also characteristically manifest an unusual profile of neurocognitive strengths and weaknesses. In the context of general cognitive impairment and difficulties in problem solving, language is relatively spared in WMS. Visuospatial abilities are dramatically impaired, however, with drawings and block design exhibiting fractionated attention to detail; in contrast, face processing is remarkably spared, remaining at the level of normal controls.9-14 This cognitive profile of peaks and valleys of abilities suggests that the deleted genes associated with WMS may lead to uneven effects on brain development and function.¹⁰

Previous neuroimaging studies suggest that subjects with WMS have wholebrain volumes that are reduced by approximately 13% when compared with normal controls, though cerebellar volume is typically preserved.¹⁵⁻¹⁷ Recent findings using higher resolution scans show that the reduction in cerebral volume is not uniform throughout the brain, but instead follows a topographic pattern that suggests a neuroanatomical substrate for some neurobehavioral features occurring in this condition. For example, compared with normal controls, the occipital lobe is disproportionately reduced in WMS, particularly on the right, while there is a proportional increase in the volume of the superior temporal gyrus (STG), cerebellum, and the frontal lobe.¹⁷ The pattern from these data indicates that subjects with WMS may have gross differences in brain morphology compared with individuals with normal brain development.

©2001 American Medical Association. All rights reserved.

SUBJECTS AND METHODS

SUBJECTS

Twenty subjects with WMS (13 women and 7 men; mean age, 28.5 ± 8.3 years; age range 19-44 years) and 20 normal controls individually matched for age and sex (13 women and 7 men; mean age, 28.5 ± 8.2 years; age range 19-48 years) were studied. Each subject gave informed consent for their participation in the study. All subjects underwent a battery of cognitive probes, neurophysiological studies, magnetic resonance imaging (MRI), and molecular genetics studies that were provided within the context of a multisite research program based at the Salk Institute for Biological Studies, La Jolla, Calif.

The diagnosis of WMS was confirmed genetically in all subjects²⁰ with WMS using fluorescent in situ hybridization probes for *elastin*, a gene found in the critical 7q11.23 deletion region.^{1,3-5} In addition, diagnosis of WMS was performed clinically, either by a medical geneticist or other physician familiar with this condition. All diagnoses were further confirmed using the WMS diagnostic scoresheet, developed by the Medical Advisory Board of the Williams Syndrome Association, Clawson, Mich. Subjects were excluded if they had any other neurological or neuropsychiatric conditions that were not typically associated with WMS. Fourteen of the subjects with WMS and their agematched controls were part of our earlier whole-brain volumetric study.¹⁷

IMAGING

Magnetic resonance images of each subject's brain were acquired using a 1.5-T GE-Signa Scanner (General Electric Co, Milwaukee, Wis). The images were acquired in the sagittal plane with a volumetric 3-dimensional radio frequency spoiled gradient echo protocol. The scan parameters were: time to repeat, 24 milliseconds; echo time, 5 milliseconds; flip angle, 45°; number of excitations, 2; matrix size, 256×192 ; field of view, 24 cm; and slice thickness, 1.2 mm. All but 2 of the 40 scans were acquired at the University of California, San Diego, Medical Center. The remaining 2 scans, both controls, were acquired using an identical scanner and pulse sequence at Stanford University Medical Center, Stanford, Calif. Image processing and analysis were performed at the Stanford Psychiatry Neuroimaging Laboratory, Stanford.

All scans were imported into the program *BrainImage 3.X*²⁰ for semiautomated removal of nonbrain tissue. Subsequent manipulations and measurements were also performed in the *BrainImage* environment. All raters were blinded to the group identity of the subjects.

The calculation of bending angle was performed identically for both cerebral and corpus callosum regions of interest (ROIs) using a semiautomated computer algorithm based on the "curved line" method^{21,22}; this computer implementation has been used in previous studies of corpus callosum morphology in our laboratory.²³ The algorithm determines the *midline* of the ROI, defined by the midpoints of lines drawn perpendicular to the ROI surface (**Figure 2**). *Bending angle* is defined as the angle whose vertex is the midpoint of the ROI midline, and whose nodes are the most anterior and posterior points on the midline. The length of the midline, and therefore the length of the structure, is automatically calculated with this algorithm.

CORPUS CALLOSUM MEASUREMENTS

The drawing of ROIs and measurement of each brain was performed based on a previously established protocol.²³ In brief, each brain was rotated in a multiplaner viewer in *Brain-Image* until the best midsagittal view was acquired. The determination of the best midsagittal slice was based on the clarity and distinction of the corpus callosum, cerebellar vermis, cerebral aqueduct, and spinal cord. The ROIs were then hand drawn around each corpus callosum, and the bending angle algorithm was applied. Interrater reliability for midline length and bending angle in datasets¹⁰ was 0.98 and 0.93, respectively, as determined by the intraclass correlation coefficient.

CEREBRAL MEASUREMENTS

A 3-dimensional Talairach-based stereotaxic grid was applied to each brain.^{19,24,25} This grid is proportional, adjusting to the size and shape of each individual brain. The sagittal slice exactly one fourth of a Talairach sector away from the midsagittal line (approximately 5 mm) was extracted for both the left and right hemispheres. Because these slices were chosen in Talairach space, they were parallel to the midsagittal plane and in proportionally the same neuro-anatomical location in each brain analyzed, just medial to the head of the caudate nucleus.

On each of the selected bilateral sagittal slices, the posterior fossa was circumscribed using methods based on a previously validated protocol.²⁶ The corpus callosum also was removed from each of the cerebral slices. The bending angle algorithm was then applied to the cerebral ROIs as described for the corpus callosum above. The reliability for midline lengths and bending angles of the right and left cerebral regions was 0.98 or higher as defined from 10 datasets.

DATA ANALYSIS

To ensure the validity of using parametric statistics, all data were first visually inspected for normality. Analyses of variance and covariance were then performed. Because initial analyses suggested an association between age and both bending angle and midline length, age was used as a covariate in all calculations. A 2-tailed *P* value of .05 or less was used as the significance level for all analyses.

The initial study of brain shape described here represents a follow-up to our most recent description of the WMS brain.¹⁷ In particular, the analyses are based on the consistent observation that the occipital lobe and cerebellum of individuals with WMS fail to conform to a standard sterotaxic grid used in our neuroimaging laboratory as well as others.¹⁷⁻¹⁹ This is the first study designed to quantify these previous qualitative observations in WMS (**Figure 1**) by directly measuring cerebral shape differences in WMS, as well as differences in the shape of the cerebrum's most prominent white matter structure, the corpus callosum.

284

Downloaded from www.archneurol.com at Salk Institute, on August 26, 2008 ©2001 American Medical Association. All rights reserved.

⁽REPRINTED) ARCH NEUROL/VOL 58, FEB 2001 WWW.ARCHNEUROL.COM

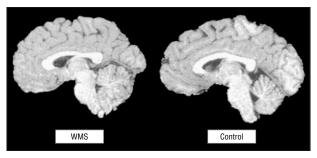

Figure 1. Midsagittal magnetic resonance imaging slice of a subject with Williams syndrome (WMS) and an age- and sex-matched control, demonstrating the qualitative cerebral shape differences in WMS. Note the significantly decreased bend of the cerebrum and the decreased size of the posterior cerebral regions in the WMS brain.

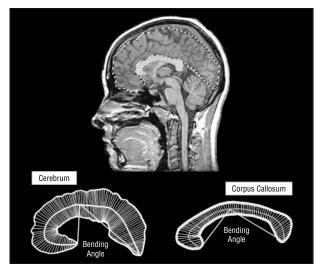

Figure 2. The curved line method of shape analysis. Multiple lines are drawn perpendicular to the surfaces of the corpus callosum or cerebrum (the number of lines drawn by the computer version is limited only by the resolution of the scan). The midline is defined as the line bisecting all of these lines. Bending angle is defined as the angle with a vertex at the point of bisection of the midline and nodes at the most anterior and posterior points on the midline. When measuring cerebral bending angle and midline length, the region of interest is not drawn on the midsagittal slice (as shown here for simplicity) but on a slice one fourth of a Talairach sector away from the midsagittal plane (adapted from Allen et al).

RESULTS

CORPUS CALLOSUM

As shown in **Figure 3**A, the corpus callosum bending angle is significantly larger in subjects with WMS than in controls (F=17.45, P<.001). The corpus callosum midline length, however, tends to be much smaller in subjects with WMS (F=22.04, P<.001) (**Figure 4**A). Because the midline length of the corpus callosum could affect the bending angle, an analysis of covariance was performed using midline length and age as covariates. This analysis suggested that the WMS corpus callosum bending angle was still larger after covarying for length and age (F=4.2, P=.05).

CEREBRAL MEASUREMENTS

In congruence with corpus callosum bending angle measurements, the analyses showed that subjects with WMS

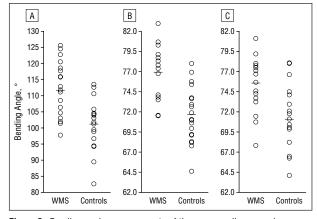

Figure 3. Bending angle measurements of the corpus callosum and cerebrum in a group of 18 patients with William syndrome (WMS) and 18 age- and sex-matched controls. A, Corpus callosum; B, left cerebrum, and C, right cerebrum.

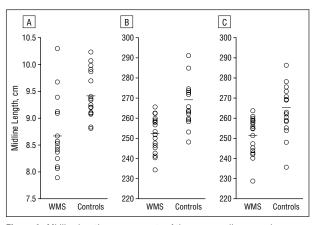

Figure 4. Midline length measurements of the corpus callosum and cerebrum. A, Corpus callosum; B, left cerebrum; and C, right cerebrum.

have cerebral bending angles significantly larger than normal for both the left (analysis of variance, F=25.7, P<.001) and right (F=14.1, P<.001) cerebral hemispheres (Figure 2B-C). Analyses of covariance covarying for age and midline length also indicated significant group differences ($F \ge 7.5$, P=.009).

Paralleling corpus callosum findings, we found cerebral midline length to be smaller in the WMS group for both left and right hemispheres ($F \ge 17.9$, P < .001 for both hemispheres). All results are summarized in the **Table**.

COMMENT

Global measures of cerebral shape in persons with WMS differ significantly from those of normal controls. Specifically, the overall length of both cerebral hemispheres is significantly smaller in the WMS group. In addition, WMS brains bend in the sagittal plane less than control brains. This group difference in bending angle could come from several sources: either the frontal lobe or the parieto-occipital lobe could be straighter, or brain volume could be disproportionately reduced in particular regions. Since previous studies have indicated that the volume of the frontal lobe is relatively spared in WMS,¹⁵

Downloaded from www.archneurol.com at Salk Institute, on August 26, 2008 ©2001 American Medical Association. All rights reserved.

Measurement	WMS	Control	Anova <i>P</i>	Ancova P
Corpus callosum				
Bending angle, degrees	112.1 ± 8.4	101.8 ± 7.9	<.001	.05†
Midline length, cm	8.67 ± .59	9.43 ± .43	<.001	<.001‡
Cerebrum				
Left cerebral bending angle, degrees	76.9 ± 3.1	71.7 ± 3.4	<.001	<.001†
Right cerebral bending angle, degrees	75.4 ± 3.1	71.4 ± 3.7	<.001	.01†
Left cerebral midline length, cm	252.91 ± 9.0	267.85 ± 10.87	<.001	<.001‡
Right cerebral midline length, cm	251.43 ± 8.85	265.30 ± 11.67	<.001	<.001‡

* All the measured structures show decreases in midline length in William syndrome (WMS) and increases in bending angle when compared with normal controls. Unless otherwise indicated, data are mean ± SD. ANOVA indicates analysis of variance; ANCOVA, analysis of covariance. †Covaried for age and midline length of the corresponding structure.

‡Covaried for age.

we believe that the basis of the shape differences lies in variation in the parieto-occipital region.

The measurement of corpus callosum shape in WMS parallels the cerebral findings. The corpora callosa of WMS subjects are shorter and tend to curve less than those of normal controls, though the group differences are smaller than that observed in the cerebrum. Though our results of shorter corpora callosa are in accord with previous findings, an earlier study found no significant shape differences between the corpora callosa of subjects with WMS and those of normal controls.²⁷ This discrepancy is most likely due to different metrics: bending angle in this study vs circularity in the previous study, the latter representing a ratio of corpus callosum length over height. Though both measures are sensitive to disproportionate differences in shape, bending angle is more sensitive to small shape differences near the anterior and posterior extremes. Since the rostral fifth of the corpus callosum has been found to be relatively preserved in subjects with WMS,²⁷ it is possible that shape differences are due to a reduction in the size of the splenium. Our laboratory's preliminary measurements of corpus callosum size have indicated that both the splenium and the isthmus (posterior body) are reduced in WMS.28 The finding of decreased splenium size in WMS supports both the neuroanatomical evidence of decreased white matter and occipital lobe volume17 as well as the neurobehavioral findings of visuospatial deficits in this condition because it is the splenium that connects bilateral parieto-occipital lobe regions.29

Other investigators have used the "mean callosal curvature," a ratio of the bending angle divided by the midline length, to subtract out a possible effect of midline length on bending angle.²¹ However, such a measure may actually amplify differences between 2 groups, increasing the chances of finding a significant difference. In addition, by combining bending angle and midline length into 1 ratio, this measure makes it difficult to determine which of the 2 variables is contributing more to an observed difference between groups. Nevertheless, to provide data that can be compared across studies, an analysis of variance of mean callosal curvature (bending angle over length) was conducted. This analysis indicated a significant difference between subjects with WMS and normal controls (F=28.0, P<.001). The difference in mean cerebral curvature also was significant for both left and right hemispheres (F=49.6, P<.001; F=25.01, P<.001, respectively).

As a syndrome with a proven genetic origin, it is likely that the neuromorphologic variations observed in WMS are caused by aberrant brain development. Both the corpus callosum and the cerebral hemispheres develop in a rostrocaudal direction.^{30,31} Premature termination of brain development on the rostrocaudal axis could produce cortical shapes much like that in the subjects with WMS described here. Furthermore, there are several genes in the 7q11.23 region that are differentially expressed in the brain, including syntaxin, CYLN2, LIM-kinase1, and WBSCR11.32-35 Hemizygosity for LIMkinase1, for example, has been correlated with visuospatial impairment for both subjects with WMS and subjects with microdeletions of only the ELN and LIMkinase genes.³⁶ Though the function of LIM-kinase1 is unknown, proteins with LIM domains are implicated as developmental regulators of cell differentiation.³⁷

Another gene in the WMS critical region, FZD9 (formerly known as FZD3, the human homologue of Drosphilia's frizzled gene), is expressed strongly in adult brains and seems to play a key role in global brain development.³⁸ FZD9 is related to the Wnt gene family, the genes of which encode for secreted signaling glycoproteins and are known to be involved in controlling early cell development, tissue differentiation, segmentation, and dorsalventral polarity.³⁹ A gene with such properties is a likely candidate for controlling the development along the anterior-posterior axis. Indeed, recent findings have found that the mouse homolog of FZD9, called Fzd9, is highly expressed in the central nervous system during its development and is expressed most strongly in the telencephalon.⁴⁰ Furthermore, the pattern of expression during development varies along the rostrocaudal axis. The FZD9 gene has also been implicated in the development of midbrain and cerebellar structures.³⁸ Further studies focused on associations among neuroanatomy, neuropsychology, and neurogenetics in WMS are likely to reveal important information regarding the neurobiological origins of the WMS phenotype.

Accepted for publication January 1, 2000.

The research presented in this manuscript was supported by grants HD33113 (Dr Bellugi) and MH01142 and

2001 **286**

Downloaded from www.archneurol.com at Salk Institute, on August 26, 2008 ©2001 American Medical Association. All rights reserved. HD31715 (Dr Reiss) from the National Inistitutes of Health, Bethesda, Md. This work was also partially supported by a grant from the University of California, Davis, Medical Investigation of Neurodevelopmental Disorders (M.I.N.D.) Institute, Davis, Calif (Dr Reiss).

We are grateful to the participants for their participation in these studies and to the local, regional, and national Williams Syndrome Associations (locations available on request).

Reprints: Allan L. Reiss, MD, Department of Psychiatry and Behavioral Sciences, Stanford University School of Medicine, 401 Quarry Rd, Stanford, CA 94305-5719 (e-mail: reiss@stanford.edu).

REFERENCES

- Ewart AK, Morris CA, Atkinson D, et al. Hemizygosity at the elastin locus in a developmental disorder, Williams syndrome. *Nat Genet.* 1993;5:11-16.
- Brondum-Nielsen K, Beck B, Gyftodimou J, et al. Investigation of deletions at 7q11.23 in 44 patients referred for Williams-Beuren syndrome, using FISH and four DNA polymorphisms. *Hum Genet.* 1997;99:56-61.
- Korenberg J, Chen X-N, Hirota H, et al. Genome structure and cognitive map of Williams Syndrome. J Cogn Neurosci. 2000;12:89-107.
- Korenberg J, Chen X-N, Lai Z, Yimlamia D, Bisighini R, Bellugi U. Williams syndrome: the search for the genetic origins of cognition [abstract]. *Hum Genet*. 1997;61:A103.
- Korenberg J, Chen X-N, Mitchell S, et al. The genomic organization of Williams syndrome [avstract]. *Hum Genet.* 1996;59(suppl):A386.
- Williams JCP, Barrat-Boyes BG, Lowe JB. Supravalvular aortic stenosis. *Circulation*. 1961;24:1311-1318.
- Nicholson WR, Hockey KA. Williams syndrome: a clinical study of children and adults. J Paediatr Child Health. 1993;29:468-472.
- Morris CA, Demsey SA, Leonard CO, Dilts C, Blackburn BL. Natural history of Williams syndrome: physical characteristics. J Pediatr. 1988;113:318-326.
- Wang PP, Bellugi U. Evidence from two genetic syndromes for a dissociation between verbal and visual-spatial short-term memory. *J Clin Exp Neuropsychol.* 1994;16:317-322.
- Wang PP, Doherty S, Rourke SB, Bellugi U. Unique profile of visuo-perceptual skills in a genetic syndrome. *Brain Cogn.* 1995;29:54-65.
- Bellugi U, Bihrle A, Jernigan T, Trauner D, Doherty S. Neuropsychological, neurological, and neuroanatomical profile of Williams syndrome. *Am J Med Genet*. 1990;6(suppl):115-125.
- Bellugi U, Lichtenberger L, Mills D, Galaburda A, Korenberg JR. Bridging cognition, the brain and molecular genetics: evidence from Williams syndrome. *Trends Neurosci.* 1999;22:197-207.
- Bellugi U, Klima E, Wang P. Cognitive and neural development: clues from genetically based syndromes. In: Magnussen D, ed. *The Life-Span Development* of Individuals: Behavioral, Neurobiological, and Psychosocial Perspectives: The Nobel Symposium. New York, NY: Cambridge University Press; 1996.
- Bellugi U, Lichtenberger L, Jones W, Lai Z, St George MI. The neurocognitive profile of Williams syndrome: a complex pattern of strengths and weaknesses. *J Cogn Neurosci.* 2000;12:7-29.
- Jernigan TL, Bellugi U, Sowell E, Doherty S, Hesselink JR. Cerebral morphologic distinctions between Williams and Down syndromes. Arch Neurol. 1993;50:186-191.
- Wang PP, Hesselink JR, Jernigan TL, Doherty S, Bellugi U. Specific neurobehavioral profile of Williams' syndrome is associated with neocerebellar hemispheric preservation. *Neurology*. 1992;42:1999-2002.

- Reiss AL, Eliez S, Schmitt JE, et al. Neuroanatomy of Williams syndrome: a highresolution MRI study. J Cogn Neurosci. 2000;12:65-73.
- Talairach J, Tournoux P, Musolino A, Missir O. Stereotaxic exploration in frontal epilepsy. Adv Neurol. 1992;57:651-688.
- Kates WR, Warsofsky IS, Patwardhan A, et al. Automated Talairach-based parcellation and measurement of cerebral lobes in children. *Psychiatry Res.* 1999; 91:11-30.
- 20. Reiss AL. Brainimage. Stanford, Calif: Stanford University; 1999.
- Peterson BS, Leckman JF, Duncan JS, et al. Corpus callosum morphology from magnetic resonance images in Tourette's syndrome. *Psychiatry Res.* 1994;55: 85-99.
- Allen LS, Richey MF, Chai YM, Gorski RA. Sex differences in the corpus callosum of the living human being. J Neurosci. 1991;11:933-942.
- Baumgardner TL, Singer HS, Denckla MB, et al. Corpus callosum morphology in children with Tourette syndrome and attention deficit hyperactivity disorder. *Neurology*. 1996;47:477-482.
- Andreasen NC, Rajarethinam R, Cizadlo T, et al. Automatic atlas-based volume estimation of human brain regions from MR images. *J Comput Assist Tomogr.* 1996;20:98-106.
- Talairach J, Tournoux P. Co-Planar Stereotaxic Atlas of the Human Brain. New York, NY: Thieme Medical Publishers Inc; 1988:122.
- Aylward EH, Reiss A. Area and volume measurement of posterior fossa structures in MRI. J Psychiatr Res. 1991;25:159-168.
- Wang PP, Doherty S, Hesselink JR, Bellugi U. Callosal morphology concurs with neurobehavioral and neuropathological findings in two neurodevelopmental disorders. Arch Neurol. 1992;49:407-411.
- Schimitt JE, Eliez S, Warsofsky IS, Bellugi U, Reiss AL. Corpus callosum morphology in Williams syndrome: relationship to genetics and behavior. *Dev Med Child Nero*. 2001. In press.
- de Lacoste MC, Kirkpatrick JB, Ross ED. Topography of the human corpus callosum. J Neuropathol Exp Neurol. 1985;44:578-591.
- Barkovich AJ, Norman D. Anomalies of the corpus callosum: correlation with further anomalies of the brain. AJR Am J Roentgenol. 1988;151:171-179.
- Huttenlocher PR. Morphometric study of human cerebral cortex development. Neuropsychologia. 1990;28:517-527.
- Nakayama T, Matsuoka R, Kimura M, et al. Hemizygous deletion of the HPC-1/ syntaxin 1A gene (STX1A) in patients with Williams syndrome. Cytogenet Cell Genet. 1998;82:49-51.
- Osborne LR, Campbell T, Daradich A, Scherer SW, Tsui LC. Identification of a putative transcription factor gene (*WBSCR11*) that is commonly deleted in Williams-Beuren syndrome. *Genomics.* 1999;57:279-284.
- Wang JY, Frenzel KE, Wen D, Falls DL. Transmembrane neuregulins interact with LIM kinase 1, a cytoplasmic protein kinase implicated in development of visuospatial cognition. J Biol Chem. 1998;273:2025-2034.
- Hoogenraad CC, Eussen BH, Langeveld A, et al. The murine *CYLN2* gene: genomic organization, chromosome localization, and comparison to the human gene that is located within the 7q11.23 Williams syndrome critical region. *Genomics*. 1998;53:348-358.
- Frangiskakis JM, Ewart AK, Morris CA, et al. *LIM-kinase1* hemizygosity implicated in impaired visuospatial constructive cognition. *Cell*. 1996;86:59-69.
- Schmeichel KL, Beckerle MC. The LIM domain is a modular protein-binding interface. *Cell*. 1994;79:211-219.
- Wang YK, Samos CH, Peoples R, Perez-Jurado LA, Nusse R, Francke U. A novel human homologue of the *Drosophila* frizzled *wnt* receptor gene binds wingless protein and is in the Williams syndrome deletion at 7q11.23. *Hum Mol Genet*. 1997;6:465-472.
- Cadigan KM, Nusse R. Wnt signaling: a common theme in animal development. Genes Dev. 1997;11:3286-3305.
- Wang YK, Sporle R, Paperna T, Schughart K, Francke U. Characterization and expression pattern of the frizzled gene Fzd9, the mouse homolog of *FZD9* which is deleted in Williams-Beuren syndrome. *Genomics*. 1999;57:235-248.